



10 – right diaphragmatic pleura  
11 – right costal part of diaphragm



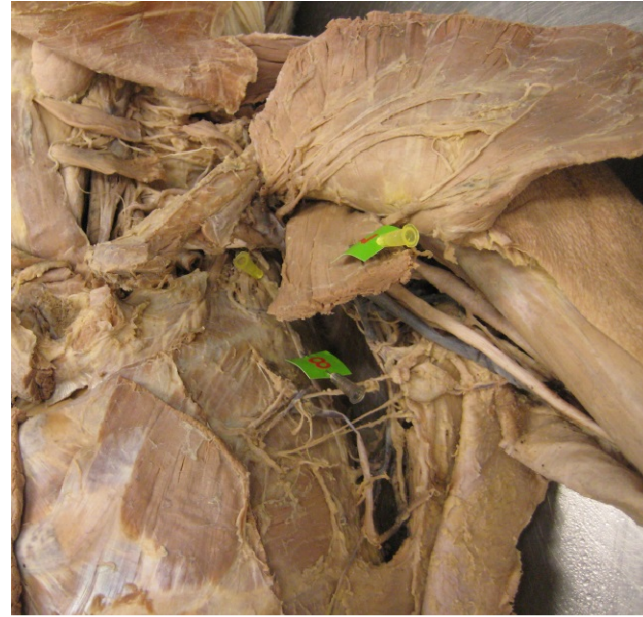

7 – left pectoralis minor m.  
8 – left long thoracic n,



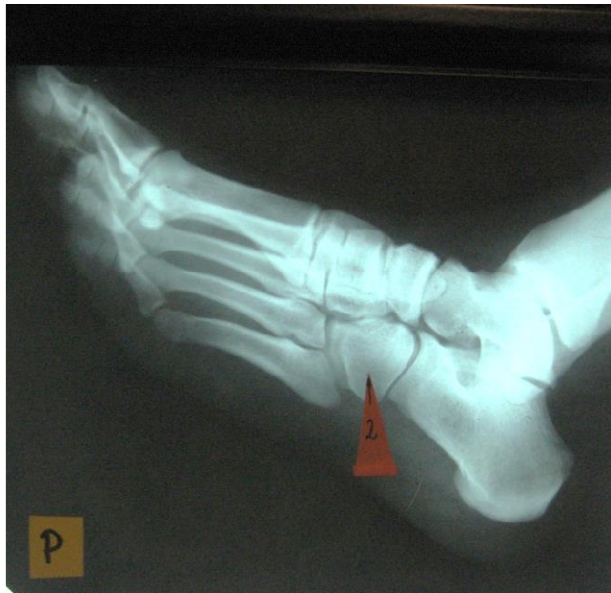

2 – right cuboid bone